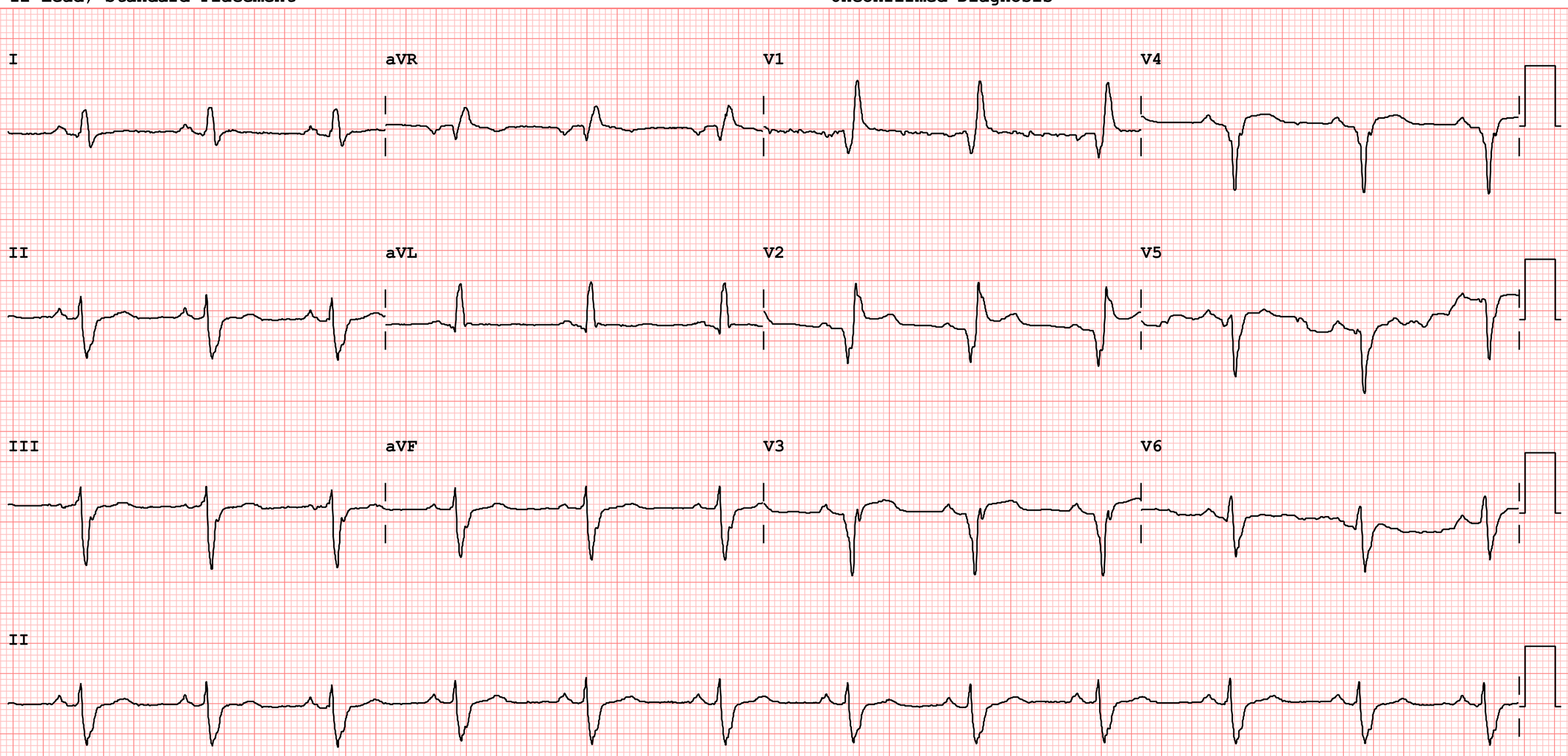
SETTIPELLI SOLOMON 11/08/2022 14:14:48

36 Years Male SRINIVASA HEART CENTRE,HNK,WGL.

Rate	71	. SINUS RHYTHM.....normal P axis, V-rate 50- 99
RR	845	. PROBABLE LEFT ATRIAL ENLARGEMENT.....P >50mS, <-0.10mV V1
PR	152	. RBBB AND LAFB.....QRSd >120mS, axis(-40,240)
QRSD	153	. BASELINE WANDER IN LEAD(S) V5,V6
QT	402	
QTcB	437	
QTcF	425	
--AXIS--		
P	26	
QRS	-70	
T	61	

- ABNORMAL ECG -

12 Lead; Standard Placement Unconfirmed Diagnosis



Device: Speed: 25 mm/sec Limb: 10 mm/mV Chest: 10.0 mm/mV F 60~ 0.15-150 Hz 100B CL P?